

Journal of Herbmed Pharmacology



Journal homepage: http://www.herbmedpharmacol.com

# Effect of *Gundelia tournefortii* L. on some cardiovascular risk factors in an animal model

Laleh Rafiee<sup>1</sup>, Mahtab Keshvari<sup>2</sup>, Ahmad Movahedian Atar<sup>3</sup>, Zahra Hamidzadeh<sup>1</sup>, Gholam Reza Dashti<sup>1</sup>, Mahmoud Rafieian-Kopaei<sup>4</sup>, Sedigheh Asgary<sup>2\*</sup>

<sup>1</sup>Physiology Research Centre, Isfahan University of Medical Sciences, Isfahan, Iran
<sup>2</sup>Isfahan Cardiovascular Research Center, Cardiovascular Research Institute, Isfahan University of Medical Sciences, Isfahan, Iran
<sup>3</sup>School of pharmacy and pharmaceutical research center, Isfahan University of Medical Sciences, Isfahan, Iran
<sup>4</sup>Medical Plants Research Center, Basic Health Sciences Institute, Shahrekord University of Medical Sciences, Shahrekord, Iran

ARTICLEINFO	A B S T R A C T			
Article Type: Original	<b>Introduction:</b> There is no certain result in the field of industrial pharmacy approaching to find effective drugs in prevention and treatment of atherosclerosis, like the control of lipid			
<i>Article History:</i> Received: 4 January 2017 Accepted: 26 August 2017	factors that are major risk factors of atherosclerosis. This study was designed to evaluate the effects of <i>Gundelia tournefortii</i> on atherosclerosis biomarkers by measuring some biochemical factors and formation of fatty streaks. <b>Methods:</b> In this preclinical study, 20 male rabbits were randomly divided into 4 groups			
	as normal diet, cholesterol diet, normal diet supplemented with <i>G. tournefortii</i> extract, and			
Keywords:	cholesterol diet supplemented with G. tournefortii extract. Fasting blood samples were taken			
<i>Gundelia tournefortii</i> Atherosclerosis	at the first and end of the study. Lipoproteins, Apo lipoproteins, fasting blood sugar (FBS), low density lipoproteins (LDL), factor VII and C-reactive protein (CRP) were measured. For each			
Cholesterol	animal, histopathology of right coronary artery, left coronary artery and aorta were also studied.			
Fatty streak	<b>Results:</b> Significant decrease in the fatty streak formation was observed in the group receiving cholesterol-rich diet supplemented with <i>G. tournefortii</i> . There were not any significant changes in measured biochemical factors except for significant reduction in factor VII when <i>G. tournefortii</i> was supplemented with high cholesterol diet. <b>Conclusion:</b> <i>Gundelia tournefortii</i> decreases atherosclerosis in hypercholesterolemic diet			
	especially by decreasing coagulating factors like factor VII. Hence, it might be beneficial in prevention of atherosclerosis.			

*Implication for health policy/practice/research/medical education:* 

*Gundelia tournefortii* is able to decrease atherosclerosis in hypercholesterolemic diet rabbits, hence, it might be beneficial in prevention of atherosclerosis.

*Please cite this paper as:* Rafiee L, Keshvari M, Movahedian Atar A, Hamidzadeh Z, Dashti GR, Rafieian-Kopaei M, et al. Effect of *Gundelia tournefortii* L. on some cardiovascular risk factors in an animal model. J Herbmed Pharmacol. 2017;6(4):191-195.

### Introduction

Cardiovascular disease (CVD) due to atherosclerosis is the leading cause of morbidity and mortality in the world (1). Atherosclerosis is a complex disease, involving many cell types and circulating mediators and resulting in an inflammatory state (2). Atherosclerotic lesions form *de novo* from focal accumulation of lipoproteins, monocytederived macrophages, and lymphocytes within the arterial wall (2). These lesions can develop as early as the second decade of life and progress into clinical disease over time. However, despite recent advances in cardiology, atherosclerosis remains an important medical problem (3). On the other hand people's inclinations for using herbal medicines have increased all over the world (4). Botanical dietary supplements (herbs) can ameliorate inflammatory process and prevent CVD at many steps in the process. Many herbs have antioxidant activity and can reduce low-density lipoprotein oxidation (4). *Gundelia tournefortii* is a spiny, thistle-like flowering plant of the genus *Gundelia*. It occurs in the semi-desert areas of Syria, Palestine, Iran, Iraq and Armenia (5). *G. tournefortii* is found as a wild herb growing during late winter and early spring on the hills in western and southern parts of Iran (6). *G. tournefortii* is used as an occasional food. In the Persian

<sup>\*</sup>Corresponding author: Sedigheh Asgary, Tel: 00983133359090, Fax: 0983133373435, Email: sasgay@yahoo.com

#### Rafiee L et al

folk medicine, the stalk of plant has been considered to be hepatoprotective and blood purifier (6). The present study was designed to examine whether *G. tournefortii* could prevent atherosclerosis by effect on some biochemical factors and formation of fatty streaks.

## **Materials and Methods**

Fresh edible stalk of *G. tournefortii* was collected during April 2006 from rural areas around Yasooj, southern Iran. The voucher specimen with code 1780 was deposited in the pharmacology department of medical science of Isfahan University.

Twenty albino male rabbits with the mean weight of  $1500 \pm 100$  g and 10 weeks age were prepared from Pasteur's Institute. Animals were fed with normal diet (Super Fosskorn) for 2 weeks and then were randomly divided into four groups of 5 rabbits in each group. Also environmental characteristics (light, temperature and access to water) were similar. For 2 months these rabbits were fed with (*a*) normal diet, (*b*) 1% cholesterol diet, (*c*) normal diet supplemented with *G. tournefortii* powder and (*d*) 1% cholesterol diet supplemented with *G. tournefortii* powder. *G. tournefortii* powder was used 1/4 % daily.

Blood samples were collected from central ear artery of overnight fasted rabbits before starting experiment and at the end of study. Plasma cholesterol, triglyceride, highdensity cholesterol (HDL-C), low-density cholesterol (LDL-C) and fasting blood sugar (FBS) levels in both, before experiment and at the end of study were determined using an automated enzymatic assay by auto analyzer Hitachi 902. Also Apo-lipoprotein A (ApoA), Apo-lipoprotein B (ApoB), oxidized LDL (Ox-LDL), C-reactive protein (CRP) and factor VII were measured at the end of experiment. ApoA and ApoB were measured enzymatically using standard PARS Azmun kits. Quantitative CRP was measured by Immunoturbidimetry method using auto analyzer Hitachi 902.

At the end of study, after anaesthetization of the rabbits with pentobarbital 5% and cutting of chest each animal was sacrificed and gross anatomic examinations and pathologic investigations were performed on the subjects. Then, the right and the left coronary arteries as well as aorta were excised and kept in 10% formalin solution to be used for pathologic evaluation. Tissue specimens were sectioned and prepared using particular histological methods and were assessed by a pathologist with respect to the presence of fatty streaks. For each animal and from each tissue specimen, either right coronary artery, left coronary artery and aorta, three consecutive sections were prepared and mounted on one slide. Prepared tissue sections were observed using light microscope (7).

#### Statistical analysis

Results were presented as the mean  $\pm$  SD. Differences

in means of biochemical factors and fatty streak scores between groups were statistically analyzed by nonparametric one-way analysis of variance (ANOVA). *P* values <0.05 were considered statistically significant. A computer program (SPSS 13.0, SPSS Inc. Chicago, IL, USA) was used for statistical analysis.

#### Results

The severity of aortic atherosclerosis, as judged by gross grading, was more marked in the group fed only with cholesterol. The control group did not show any evidence of atherosclerosis. Histological findings showed significant increase in the fatty streak formation in rich cholesterol diet compared with normal diet group in both left and right coronary arteries (P=0.01, P=0.01, Respectively). In this study, significant decrease in the fatty streak formation was observed in the group receiving cholesterol-rich diet supplemented with *G. tournefortii*, compared with the group fed cholesterol rich diet (Figure 1) (P<0.05, P<0.05, respectively) (Table 1).

Statistically significant increase was found on some biochemical factors like Cholesterol, TG, HDL-C, LDL-C, FBS, ApoB and Factor VII of cholesterol-rich group compared with control group. Also the differences for ApoA, CRP and Ox-LDL were not significant between these two groups (Table 2).

At the end of experimental period, significant increase was observed in the amount of FBS in the group supplemented with *G. tournefortii*, compared with the control group (Table 2).

Factor VII significantly decrease and FBS significantly increase in the group fed cholesterol rich diet supplemented with *G. tournefortii*, compared with the group fed cholesterol rich diet (Table 2).

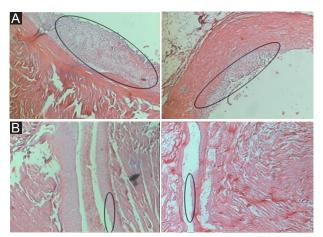

Left coronary arteries

Right coronary arteries

**Figure 1.** (A) Microanatomies of left and right coronary arteries in rich cholesterol diet. By x40 magnifications, high grade of fatty streak formation was observed. (B) Microanatomies of left and right coronary arteries in cholesterol-rich diet supplemented with *Gundelia tournefortii*. By x40 magnifications, a smooth surface, without any fatty streak level was observed. Table 1. Histological results of aorta and right and left coronary according to the diet group

	Control	Control + Gundelia tournefortii	Cholesterol rich	Cholesterol rich + Gundelia tournefortii
Aorta	0±0	0±0	2.80±0.44 <sup>a</sup>	1.8±0.83 <sup>b</sup>
Right coronary artery	0±0	0±0	2.6±0.54ª	1±0.7 <sup>b</sup>
Left coronary artery	0±0	0±0	3±1ª	1±0.7 <sup>b</sup>

The mean ± SD of fatty streak is compared according to the diet group. Using *Gundelia tournefortii* significantly decreased the fatty streak formation in the group receiving cholesterol rich diet.

<sup>a</sup> Significantly different from control group (P < 0.01).

<sup>b</sup> Significantly different from cholesterol rich group (P < 0.05).

Table 2. Comparison of the mean ± SD of biochemical factors between the control group, cholesterol rich group, control group supplemented with *Gundelia tournefortii* and cholesterol rich group supplemented with *Gundelia tournefortii* at the end of experimental period

	Control diet	Cholesterol rich diet	Control diet+ G.t.	Cholesterol rich diet + G.t.
Chol (mg/dL)	41.7±5.26	1186.25±22.29ª	41.7±5.26	1175.2±21.05
TG (mg/dL)	73.75±10.78	403.5±277.5°	73.75±10.78	253.6±115.9
HDL-C (mg/dL)	12±5.94	108.7±24.99°	12±5.94	116±13.98
LDL-C (mg/dL)	15±3.7	996.8±21.59°	15±3.7	1008.48±30.3
FBS (mg/dL)	45±22.31	80.5±2.51°	105.2±25.99 <sup>b</sup>	96.2±8.64°
CRP (mg/dL)	4±4.96	2.5±1.91	4±4.96	5.2±8.34
ApoA (mg/dL)	30.75±3.77	39.75±5.31	30.75±3.77	43.4±3.5
ApoB (mg/dL)	70±20	75±32.96	70±20	72 ±28.08
Factor VII	224±8.32	440.5±45.98 <sup>a</sup>	250±20.74	380.8±28.14 <sup>c</sup>
Ox-LDL (mg/dL)	1.25±0.2	1.67±0.37	1.18±0.33	1.18±0.49

Abbreviations: G.t, *Gundelia tournefortii*; Chol, cholesterol; CRP, C-reactive protein; FBS, fasting blood sugar; TG, triglyceride.

<sup>a</sup> Significantly different from control group (P < 0.05); <sup>b</sup> Significantly different from control group (P < 0.05); <sup>c</sup> Significantly different from cholesterol rich group (P < 0.05)

## Discussion

In this study we showed that use of *Gundelia* tournefortii with high cholesterol diet decreases significantly fatty streak formation in left and right coronary arteries. It seems that *G. tournefortii* exerts its effect by reduction of coagulation factor VII, because factor VII significantly decreased in *G. tournefortii* group supplemented with high cholesterol diet.

In the present study we observed that dietary treatment of rabbits with high cholesterol diet caused hyperlipidemia which was in accordance with a previous investigation (8). Using *G. tournefortii* caused non-significant decrease of all lipid factors in cholesterol rich diet supplemented with *G. tournefortii*.

It has been shown that antioxidant compounds can reduce Ox-LDL one of atherosclerosis risk factors. *G. tournefortii* has an antioxidant component but Ox-LDL was not changed in diet with *G. tournefortii* in our study (9).

Also supplementing *G. tournefortii* with normal diet did not affect fatty streak formation but significantly increased FBS.

In high cholesterol diet, fatty streak formation has increased in left and right coronary (10,11). In rich-cholesterol diet group supplemented with *G. tournefortii*, the formation of fatty streak was inhibited (Table 1). Scopoletin component in *G. tournefortii* prevented fatty streak formation (12). In our study in diet with G. tournefortii the amount of factor VII was decreased. Factor VII, a serine-protease zymogen, is the protein component of the macromolecular complex which initiates the extrinsic pathway of the coagulation cascade (13). A close relation between blood coagulation and atherosclerosis is supported by studies revealing the presence of specific coagulation proteins within an atherosclerotic lesion (14,15). Tissue factor and factor VII, of which the complex is the principal initiator of coagulation in vivo, are expressed on macrophages and vascular smooth muscle cells within the arterial vessel wall and atherosclerotic lesion (16,17). Both proteins potentially participate in multiple pro-atherogenic processes such as migration and proliferation of smooth muscle cells (18), inflammation, and angiogenesis (19). In addition to the single effects of each protein, the local interaction between macrophage/smooth muscle cells-derived tissue factor and factor VII may provide a catalytic complex for subsequent generation of thrombin and fibrin, of which the latter is also detectable in atherosclerotic lesions (20,21).

David Green showed positive association of factor VII with CC-IMT (Common carotid intima-media thickness). This association between factor VII and IMT was observed in age/gender/race adjusted analyses, but was attenuated after adjustment for BMI, total cholesterol and HDL-cholesterol, thus factor VII is not an independent risk factor for carotid thickness (22). Elevated levels of factor VII have been reported in persons with carotid wall thickening (23), and in men with coronary events (24). Factor VII is increased in women with coronary atheroma (25) and common factor VII haplotypes contribute to the risk of myocardial infraction in women (26). In our study, presumably, *G. tournefortii* exerted its effects on inhibition of fatty streak formation by decreasing factor VII.

Also another study recorded fluvastatin was able to inhibit the formation of fatty streak without any decrease in cholesterol amount and this was like *G. tournefortii* effect (27). Studies with *Cynara scolymus* L. which is from the same family as *G. tournefortii* has previously shown that it has anti-atherosclerosis property because it contains antioxidant component and it can decrease cholesterol by inhibition of its synthesis. Also it can inhibit oxidation of LDL cholesterol, so it is a suitable plant for food diet improvement (28-30).

#### Conclusion

The results of the present study suggest that the *G. tournefortii* extract by inhibiting the fatty streak formation as the first step of atherosclerosis can be considered as a candidate for a new drug for these purposes. Active component of *G. tournefortii* extract needs further investigation.

## Authors' contributions

All contributed to the study. LR, MK, AMA, ZH, GH, RD and SA acquired data and prepared the drafting. MK and SA revised it critically for important intellectual content and submitted it. All read and confirmed the article for publication.

# **Conflict of interests**

The authors declared no competing interests.

## **Ethical considerations**

Ethical issues (including plagiarism, misconduct, data fabrication, falsification, double publication or submission, redundancy) have been completely observed by the authors.

## **Funding/Support**

This research was financially supported by the authors.

#### References

- Dahlen GH, Ekstedt B. The importance of the relation between lipoprotein(a) and lipids for development of atherosclerosis and cardiovascular disease. J Intern Med. 2001;250(3):265-7.
- Libby P, Okamoto Y, Rocha VZ, Folco E. Inflammation in atherosclerosis: transition from theory to practice. Circ J. 2010;74(2):213-20.
- 3. Koschinsky ML. Lipoprotein(a) and atherosclerosis: new

perspectives on the mechanism of action of an enigmatic lipoprotein. Curr Atheroscler Rep. 2005;7(5):389-95.

- Heber D. Herbs and atherosclerosis. Curr Atheroscler Rep. 2001;3(1):93-6.
- Karis PO, Eldenäs P, Källersjö M. New evidence for the systematic position of *Gundelia* L. with notes on delimitation of Arctoteae (Asteraceae). Taxon. 2001;50(1):105-114. doi: 10.2307/1224514.
- Jamshidzadeh A, Fereidooni F, Salehi Z, Niknahad H. Hepatoprotective activity of *Gundelia tourenfortii*. J Ethnopharmacol. 2005;101(1-3):233-7. doi: 10.1016/j. jep.2005.04.013.
- George J, Afek A, Gilburd B, Levkovitz H, Shaish A, Goldberg I, et al. Hyperimmunization of apo-E-deficient mice with homologous malondialdehyde low-density lipoprotein suppresses early atherogenesis. Atherosclerosis. 1998;138(1):147-52.
- Asgary S, Naderi GA, Dashti GR, Paknahad Z. Effect of an anti-inflammatory drug (Piroxicam) on some biochemical factors and development of experimental atherosclerosis in rabbits. ARYA Atheroscler. 2010;1(1).
- Çoruh N, Sag`dıçog`lu Celep AG, Özgökçe F, İşcan M. Antioxidant capacities of Gundelia tournefortii L. extracts and inhibition on glutathione-S-transferase activity. Food Chem. 2007;100(3):1249-53. doi: 10.1016/j. foodchem.2005.12.008.
- Berliner JA, Navab M, Fogelman AM, Frank JS, Demer LL, Edwards PA, et al. Atherosclerosis: basic mechanisms. Oxidation, inflammation, and genetics. Circulation. 1995;91(9):2488-96.
- Anderson TJ, Meredith IT, Yeung AC, Frei B, Selwyn AP, Ganz P. The effect of cholesterol-lowering and antioxidant therapy on endothelium-dependent coronary vasomotion. N Engl J Med. 1995;332(8):488-93. doi: 10.1056/ nejm199502233320802.
- Halabi S, Battah AA, Aburjai T, Hudaib M. Phytochemical and antiplatelet investigation of *Gundelia tournifortii*. Pharm Biol. 2005;43(6):496-500. doi: 10.1080/13880200500220268.
- Kumar A, Fair DS. Specific molecular interaction sites on factor VII involved in factor X activation. Eur J Biochem. 1993;217(2):509-18.
- Levi M, van der Poll T, Buller HR. Bidirectional relation between inflammation and coagulation. Circulation. 2004;109(22):2698-704. doi: 10.1161/01. cir.0000131660.51520.9a.
- Esmon CT. The interactions between inflammation and coagulation. Br J Haematol. 2005;131(4):417-30. doi: 10.1111/j.1365-2141.2005.05753.x.
- Wilcox JN, Smith KM, Schwartz SM, Gordon D. Localization of tissue factor in the normal vessel wall and in the atherosclerotic plaque. Proc Natl Acad Sci U S A. 1989;86(8):2839-43.
- Wilcox JN, Noguchi S, Casanova J. Extrahepatic synthesis of factor VII in human atherosclerotic vessels. Arterioscler Thromb Vasc Biol. 2003;23(1):136-41.
- Pyo RT, Sato Y, Mackman N, Taubman MB. Mice deficient in tissue factor demonstrate attenuated intimal hyperplasia in response to vascular injury and decreased smooth muscle cell migration. Thromb Haemost. 2004;92(3):451-8. doi: 10.1160/th04-02-0122.

- Versteeg HH, Ruf W. Emerging insights in tissue factordependent signaling events. Semin Thromb Hemost. 2006;32(1):24-32. doi: 10.1055/s-2006-933337.
- Bini A, Fenoglio JJ Jr, Mesa-Tejada R, Kudryk B, Kaplan KL. Identification and distribution of fibrinogen, fibrin, and fibrin(ogen) degradation products in atherosclerosis. Use of monoclonal antibodies. Arteriosclerosis. 1989;9(1):109-21.
- 21. Smith EB, Thompson WD. Fibrin as a factor in atherogenesis. Thromb Res. 1994;73(1):1-19.
- Green D, Foiles N, Chan C, Kang J, Schreiner PJ, Liu K. An association between clotting factor VII and carotid intima-media thickness: the CARDIA study. Stroke. 2010;41(7):1417-22. doi: 10.1161/strokeaha.110.580100.
- 23. Wu KK, Folsom AR, Heiss G, Davis CE, Conlan MG, Barnes R. Association of coagulation factors and inhibitors with carotid artery atherosclerosis. Early results of the Atherosclerosis Risk in Communities (ARIC) Study. Ann Epidemiol. 1992;2(4):471-80.
- Junker R, Heinrich J, Schulte H, van de Loo J, Assmann G. Coagulation factor VII and the risk of coronary heart disease in healthy men. Arterioscler Thromb Vasc Biol. 1997;17(8):1539-44.
- 25. Ossei-Gerning N, Wilson IJ, Grant PJ. Sex differences in

coagulation and fibrinolysis in subjects with coronary artery disease. Thromb Haemost. 1998;79(4):736-40.

- 26. Reiner AP, Carlson CS, Rieder MJ, Siscovick DS, Liu K, Chandler WL, et al. Coagulation factor VII gene haplotypes, obesity-related traits, and cardiovascular risk in young women. J Thromb Haemost. 2007;5(1):42-9. doi: 10.1111/j.1538-7836.2006.02279.x.
- Mitani H, Egashira K, Kimura M. HMG-CoA reductase inhibitor, fluvastatin, has cholesterol-lowering independent "direct" effects on atherosclerotic vessels in high cholesterol diet-fed rabbits. Pharmacol Res. 2003;48(5):417-27.
- 28. Gebhardt R. Inhibition of cholesterol biosynthesis in primary cultured rat hepatocytes by artichoke (*Cynara scolymus* L.) extracts. J Pharmacol Exp Ther. 1998;286(3):1122-8.
- Coinu R, Carta S, Urgeghe PP, Mulinacci N, Pinelli P, Franconi F, et al. Dose-effect study on the antioxidant properties of leaves and outer bracts of extracts obtained from Violetto di Toscana artichoke. Food Chem. 2007;101(2):524-31. doi: 10.1016/j.foodchem.2006.02.009.
- Jimenez-Escrig A, Dragsted LO, Daneshvar B, Pulido R, Saura-Calixto F. In vitro antioxidant activities of edible artichoke (*Cynara scolymus* L.) and effect on biomarkers of antioxidants in rats. J Agric Food Chem. 2003;51(18):5540-5. doi: 10.1021/jf030047e.